



This is an enhanced PDF from The Journal of Bone and Joint Surgery The PDF of the article you requested follows this cover page.

Humeral Fixation by Press-Fitting of a Tapered Metaphyseal Stem: A Prospective Radiographic Study

Frederick A. Matsen, III, Joseph P. Iannotti and Charles A. Rockwood, Jr. *J Bone Joint Surg Am.* 2003;85:304-308.

This information is current as of November 10, 2007			
Subject Collections	Articles on similar topics can be found in the following collections		
	Shoulder/Elbow (361 articles) Primary Arthroplasty (482 articles)		
Reprints and Permissions	Click here to order reprints or request permission to use material from this article, or locate the article citation on jbjs.org and click on the [Reprints and Permissions] link.		
Publisher Information	The Journal of Bone and Joint Surgery 20 Pickering Street, Needham, MA 02492-3157 www.jbjs.org		

COPYRIGHT © 2003 BY THE JOURNAL OF BONE AND JOINT SURGERY, INCORPORATED

Humeral Fixation by Press-Fitting of a Tapered Metaphyseal Stem

A PROSPECTIVE RADIOGRAPHIC STUDY

BY FREDERICK A. MATSEN III, MD, JOSEPH P. IANNOTTI, MD, PHD, AND CHARLES A. ROCKWOOD JR., MD

Investigation performed at the Department of Orthopaedics and Sports Medicine, University of Washington, Seattle, Washington; the Department of Orthopaedic Surgery, The Cleveland Clinic Foundation, Cleveland, Ohio; and the Department of Orthopaedics, University of Texas Health Science Center, San Antonio, Texas

Background: The technique of shoulder arthroplasty requires a method for securely and durably fixing the humeral component in the medullary canal of the proximal part of the humerus. As an alternative to fixation by cementing or tissue ingrowth, we explored the effectiveness of using a prosthesis with a metaphyseal taper from the anatomic neck to the diaphysis. This component is designed to obtain press-fit fixation in the cancellous bone of the metaphysis rather than in the cortical bone of the diaphysis. We tested the hypothesis that this press-fit humeral stem, designed to respect the taper of the proximal part of the humeral canal, would be associated with a low rate of loosening in patients managed with primary shoulder arthroplasty for osteoarthritis.

Methods: A prospective study was conducted to evaluate the prevalence of radiolucent lines around press-fit humeral prostheses. One hundred and thirty-one patients with glenohumeral osteoarthritis were followed for a minimum of two years. A zonal method of evaluating radiolucent lines was established. Shift in position and subsidence were judged qualitatively.

Results: No component showed subsidence or a shift in position. Fifty shoulders (39%) had no radiolucency. Two shoulders had radiolucency around the proximal part of the prosthesis, and seventy-five had radiolucency at the distal tip. Eleven radiolucencies were ≥ 1 mm in width. A neutral stem orientation was significantly less likely to be associated with radiolucency (p = 0.026). The prevalence of radiolucent lines did not differ between patients managed with hemiarthroplasty and those managed with total shoulder arthroplasty, and it did not increase with longer periods of follow-up.

Conclusions: In patients managed with shoulder arthroplasty, the fixation of a press-fit humeral component that has a tapered metaphyseal segment is comparable with that reported for cemented components and superior to that reported for press-fit cylindrical components.

Clinical Relevance: This type of fixation may provide an alternative to cementing of the humeral stem in individuals with glenohumeral osteoarthritis.

Level of Evidence: Therapeutic study, <u>Level IV</u> (case series [no, or historical, control group]). See Instructions to Authors for a complete description of levels of evidence.

The technique of shoulder arthroplasty requires a method for securely and durably fixing the humeral component in the medullary canal of the proximal part of the humerus. Historically, this fixation has been accomplished by the insertion of the component stem into unprepared bone, the insertion of the component stem into a medullary canal that has been reamed to the stem diameter, the insertion of the component body into a medullary space that has been reamed and then broached, the use of cement for fixation, and the use of a component with the capacity for tissue ingrowth. Each of these methods can be successful, but each also has limitations, such as

the development of radiolucent lines around the implant, substantial rates of loosening, difficulty with component extraction for revision, and the risk of complications¹⁻¹⁷.

As an alternative to fixation by cementing or tissue ingrowth, we explored the effectiveness of inserting a prosthesis that has a metaphyseal taper from the anatomic neck to the diaphysis¹³. This component is designed to obtain a press-fit in the cancellous bone of the metaphysis rather than in the cortical bone of the diaphysis. We tested the hypothesis that this press-fit humeral stem, designed to respect the taper of the proximal humeral canal, would be associated with a low rate THE JOURNAL OF BONE & JOINT SURGERY · IBIS.ORG VOLUME 85-A · NUMBER 2 · FEBRUARY 2003

Anterior (Fig. 1-A) and medial (Fig. 1-B) views of the broach used in the present study; note the taper in the medullary area.

of loosening in patients managed with primary arthroplasty for glenohumeral osteoarthritis.

Materials and Methods

Fig. 1-A

press-fit humeral component that incorporates a meta-A physeal taper (Global; DePuy Orthopaedics, Warsaw, Indiana) was implanted without cement in 131 patients with glenohumeral osteoarthritis. The body of the prosthesis has a cylindrical diaphysis (ranging in size from 6 to 14 mm in 2mm diametral increments) with proportionately sized metaphyseal elements¹³. The insertion technique includes the use of progressively larger cylindrical reamers until the first bite is achieved in the diaphysis. Reaming beyond this point is discouraged in order to minimize the risk of diaphyseal weakening and fracture. The metaphysis is then shaped with a broach that is scaled to the diaphyseal diameter (Figs. 1-A and 1-B). The rotational orientation of the broach is kept constant during broaching. This technique involves removal of only the amount of bone necessary to accommodate the prosthesis. During the study, if the prosthesis did not have sufficient stability after press-fitting (for example, if it could be moved with manually applied loads), cancellous bone harvested from the humeral head was added to the metaphyseal medullary space prior to insertion of the prosthesis.

The surgical procedures were performed by ten experienced shoulder surgeons, all of whom were members of a group of clinical investigators conducting prospective clinical research on shoulder arthroplasty performed with use of this particular prosthesis (Global; DePuy). The selection of patients for the present study was left to the discretion of the individual surgeons. The inclusion criterion was that, at the time of surgery, the surgeon concluded that the press-fit of the prosthesis was secure. The recommended criteria for confirming the initial security of fixation were (1) that the prosthesis required tapping with a mallet to drive it into its final position and (2) that the prosthesis could not be moved manually after insertion. All 131 arthroplasties that were performed by these ten surgeons and for which there was a minimum of two years of radiographic follow-up were included in this study.

The initial and follow-up radiographs for these 131 patients were submitted to an independent radiologist for zonal analysis of radiolucent lines with use of an adaptation of the system described by Gruen et al.¹⁸. Four patients (one of whom had had a total shoulder arthroplasty and three of whom had had a hemiarthroplasty) were excluded because the radiologist determined that the radiographs were inadequate for interpretation. The demographic data for the remaining 127 patients are shown in Table I. For the evaluation of radiolucent lines, the area of humeral fixation was divided into seven zones: zones 1 and 7 were the lateral and medial aspects of the proximal third of the area containing the stem; zones 2 and 6 were the lateral and medial aspects of the middle third of the area containing the stem; zones 3 and 5 were the lateral and medial aspects of the distal third of the area containing the stem; and zone 4 was the area at the tip of the stem. The maximum thickness of any radiolucent line in each of these zones was recorded as the radiolucency for that zone (Figs. 2, 3-A, and 3-B). The radiologist also made a qualitative assessment of whether the prosthesis was in an obvious varus or valgus position; otherwise, the position of the component was considered to be neutral. Postoperative and follow-up radio-

No. of patients	127*			
Age† (yr)	63.7 (40-91)			
Male:female ratio	88:39			
Duration of follow-up† (mo)	35.5 (24-84)			
No. of hemiarthroplasties/no. of total shoulder arthroplasties	34/93			
*Data are given only for the patients who had suitable radio-				

TABLE I Data on the Patients

graphs for analysis. [†]The data are given as the average, with the range in parentheses.

HUMERAL FIXATION BY PRESS-FITTING OF A TAPERED METAPHYSEAL STEM

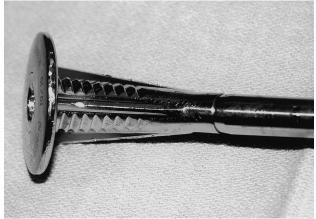



Fig. 1-B

The Journal of Bone & Joint Surgery · JBJS.org Volume 85-A · Number 2 · February 2003

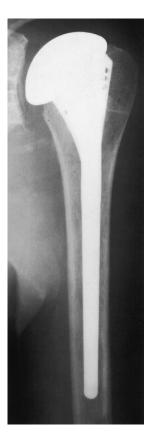

Fig. 2

Radiograph of a well-fixed press-fit humeral component, showing no radiolucent lines at four years after surgery.

graphs were compared to enable the radiologist to make a qualitative judgment regarding whether subsidence or a shift in position had occurred. Any component with subsidence or a shift in position was deemed to be loose. An analysis of variance was conducted to compare the radiolucency rates among the shoulders with neutral, varus, and valgus components as well as between patients who had had a hemiarthroplasty and those who had had a total shoulder arthroplasty. The relationship between the radiolucency rate and the duration of followup was subjected to a correlation analysis.

Results

N o component showed subsidence or a shift in position. Fifty (39%) of the 127 shoulders with suitable radiographs had no radiolucency. Of the seventy-seven shoulders that had some radiolucency, two had radiolucency in the proximal four zones and seventy-five had radiolucency only at the distal tip. Only eleven radiolucent lines were ≥ 1 mm in width (Fig. 4). A neutral stem orientation was significantly less likely to be associated with radiolucency (Table II). The rate of radiolucent lines was not different between patients who had had a hemiarthroplasty and those who had had a total shoulder arthroplasty (59% [twenty of thirty-four] compared with 61% [fifty-seven of ninety-three]). During the first four postoperative years, the duration of follow-up did not influence the radiolucency rate; specifically, the radiolucency rate was 60% (thirty-three of fiftyfive) among patients who had been followed for at least twentyfour months, 69% (twenty-nine of forty-two) among those HUMERAL FIXATION BY PRESS-FITTING OF A TAPERED METAPHYSEAL STEM

who had been followed for at least thirty-six months, and 50% (fifteen of thirty) for those who had been followed for at least forty-eight months.

Discussion

The technique of shoulder arthroplasty requires a method for securely and durably fixing the humeral component in the medullary canal of the proximal part of the humerus. The complexities of the shape of the proximal medullary canal include (1) a substantial metaphyseal canal at the anatomic neck of the humerus where the proximal end of the prosthesis rests, (2) a smaller canal in the diaphysis at the distal end of the prosthesis, and (3) a taper between the two. Robertson et al. recently pointed out that the shape of the canal is more complex than previously recognized in that the cross sections of the proximal part of the humerus are elliptical, with a spiraling major axis from proximal to distal¹⁹. Those authors also pointed out that the average taper is from a cross-sectional area of 1300 mm² at the surgical neck to 339 mm² in the diaphysis but that "proximal humeral morphology was extremely variable as highlighted by the large ranges of measurements seen for all variables."19 In the early days of shoulder arthroplasty, only a few sizes of straight stems were available⁹⁻¹¹. As a result, a secure press-fit of the stem

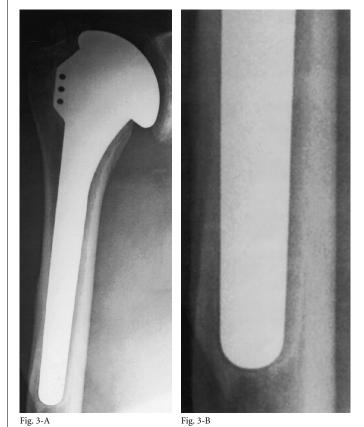

Fig. 3-A Radiograph of a shoulder with a press-fit humeral component, showing a radiolucent line with a width of >2 mm in zone 4 at three years after surgery. **Fig. 3-B** Close-up radiograph showing the radiolucent line in zone 4.

306

The Journal of Bone & Joint Surgery - jbjs.org Volume 85-A - Number 2 - February 2003

TABLE II Prevalence of Radiolucent Lines Around Varus,Valgus, and Neutral Components					
	Orientation of Humeral Component				
	Varus	Valgus	Neutral		
No. of shoulders	10	6	111		
No. of shoulders with radiolucent lines	9 (90%)	5 (83%)	63 (57%)*		
*P = 0.026.					

in the canal often could not be achieved, and cement was necessary for secure fixation.

In the past, cylindrical medullary reamers were used in an attempt to convert part of the shape of the medullary canal to a cylinder corresponding with the diameter of a limited number of humeral component stems⁸. While this approach enabled the press-fitting of more stems, a cylindrical stem still had the potential to slide and rotate within a cylindrical canal (Fig. 5). In 1990, Neer pointed out, "When a good fit has been obtained in the humerus, there has rarely been a problem of loosening of the implant. A loose fit with motion may result in further resorption of the bone and further loosening. Unless a firm press fit is obtained, a grouting material, currently acrylic cement should be added."⁸

As predicted by Neer, radiographic evaluations in short and intermediate-term follow-up studies have revealed a small but definite prevalence of implant subsidence or complete radiolucent lines^{2-5,12}. Complete radiolucent lines have been reported more frequently around uncemented humeral components^{1-7,12,14}. In a series of 113 total shoulder arthroplasties HUMERAL FIXATION BY PRESS-FITTING OF A TAPERED METAPHYSEAL STEM

performed with a straight-stemmed (Neer) prosthesis between 1975 and 1981, a shift in position of the humeral component occurred in forty of the eighty-one shoulders with a press-fit stem and in none of the shoulders with a cemented stem¹⁷. In a more recent update, seventy-two shoulders in which a total shoulder arthroplasty was performed with use of the Neer-II press-fit humeral component were followed radiographically for an average of 4.1 years (range, 2.0 to 7.8 years)¹⁵. The humeral component was considered to be at risk for clinical loosening when a radiolucent line measuring ≥ 2 mm in width was present in more than two zones or when tilt or subsidence was identified on sequential radiographs by a majority of the three independent observers. Forty components (55.6%) were judged to be at risk. The group with an at-risk humeral component had no identifiable characteristics other than a longer average duration of follow-up (4.7 years compared with 3.3 years, p = 0.001). Humeral components that were at risk were associated with a higher rate of endosteal erosion (p = 0.04)and a greater number of zones with sclerosis. Radiographic changes around Neer-II uncemented humeral components are common. None of the humeri in the present study would be considered to be at risk according to the criteria of Sanchez-Sotelo et al.15.

Press-fitting has the advantages of preserving bone stock and facilitating revision. The results of the present study indicate that press-fitting of a humeral component with a tapered metaphyseal segment can provide fixation that is comparable with that reported for cemented components and superior to that reported for press-fit cylindrical stems.

The results of the present study must be viewed in light of certain limitations. The surgeons were experienced in shoulder arthroplasty and, as such, may not be representative of surgeons in community practice. The surgeons used their

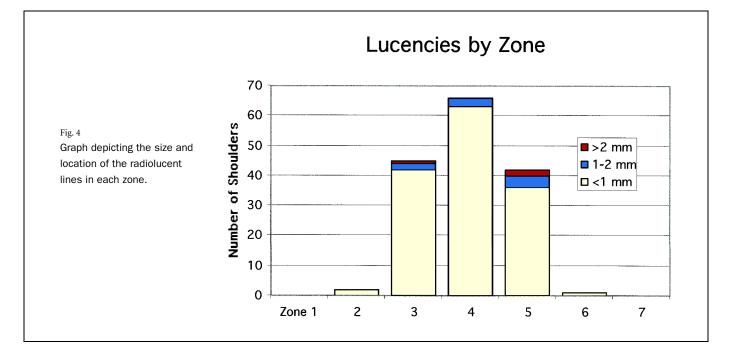

The Journal of Bone & Joint Surgery · jbjs.org Volume 85-A · Number 2 · February 2003

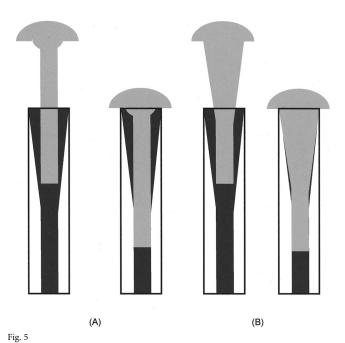

Illustrations of a prosthesis designed to fit a reamed diaphysis (*A*) and a prosthesis designed to fit a broached metaphysis (*B*).

own clinical judgment to determine which patients were appropriate for this prosthesis and this technique of fixation. Data on the patients who were excluded from the study by the individual surgeons are not available. In the cases of the 131 patients described here, the surgeons determined that satisfactory fit was achieved at the time of surgery. We do not have data regarding the cases in which the surgeons determined that difficulties were sufficient to preclude the use of this pressfit approach. The duration of follow-up was limited, and HUMERAL FIXATION BY PRESS-FITTING OF A TAPERED METAPHYSEAL STEM

longer-term evaluation may reveal a different radiolucency rate. The radiographic results were not correlated with the clinical outcome; thus, the clinical importance of these radiolucent lines was not established in the present study. Finally, the individual variations in technique among surgeons were not documented to determine if they had an effect on the prevalence or magnitude of radiolucent lines. In spite of these limitations, the fact remains that this group of metaphyseal press-fit stems demonstrated no radiographic loosening at five to seven years of follow-up. This type of fixation may be an effective alternative to cementing the humeral stem in individuals with glenohumeral osteoarthritis.

NOTE: This investigation was supported in part by the Douglas T. Harryman II/DePuy Endowed Chair for Shoulder and Elbow Research.

Frederick A. Matsen III, MD

Department of Orthopaedics and Sports Medicine, University of Washington, Box 356500, 1959 N.E. Pacific Street, Seattle, WA 98195-6500. Email address: matsen@u.washington.edu

Joseph P. Iannotti, MD, PhD

Department of Orthopaedic Surgery, The Cleveland Clinic Foundation, 9500 Euclid Avenue, Cleveland, OH 44195

Charles A. Rockwood Jr., MD

Department of Orthopaedics, University of Texas Health Science Center at San Antonio, 7703 Floyd Curl Drive, San Antonio, TX 78284

The authors did not receive grants or outside funding in support of their research or preparation of this manuscript. They did not receive payments or other benefits or a commitment or agreement to provide such benefits from a commercial entity. A commercial entity (DePuy) paid or directed, or agreed to pay or direct, benefits to a research fund, foundation, educational institution, or other charitable or nonprofit organization with which the authors are affiliated or associated.

References

- Barrett WP, Thornhill TS, Thomas WH, Gebhart EM, Sledge CB. Nonconstrained total shoulder arthroplasty in patients with polyarticular rheumatoid arthritis. J Arthroplasty. 1989;4:91-6.
- Barrett WP, Franklin JL, Jackins SE, Wyss CR, Matsen FA 3rd. Total shoulder arthroplasty. J Bone Joint Surg Am. 1987;69:865-72.
- Boyd AD Jr, Thomas WH, Scott RD, Sledge CB, Thornhill TS. Total shoulder arthroplasty versus hemiarthroplasty. Indications for glenoid resurfacing. J Arthroplasty. 1990;5:329-36.
- 4. Cofield RH. Total shoulder arthroplasty with the Neer prosthesis. J Bone Joint Surg Am. 1984;66:899-906.
- Cofield RH, Edgerton BC. Total shoulder arthroplasty: complications and revision surgery. Instr Course Lect. 1990;39:449-62.
- Frich LH, Moller BN, Sneppen O. Shoulder arthroplasty with the Neer Mark-II prosthesis. Arch Orthop Trauma Surg. 1988;107:110-3.
- Gristina AG, Romano RL, Kammire GC, Webb LX. Total shoulder replacement. Orthop Clin North Am. 1987;18:445-53.
- 8. Neer CS II. Shoulder reconstruction. Philadelphia: WB Saunders; 1990.
- 9. Neer CS, Brown TH Jr, McLaughlin HL. Fracture of the neck of the humerus with dislocation of the head fragment. *Am J Surg.* 1953;85:252-8.
- 10. Neer CS II. Articular replacement for the humeral head. *J Bone Joint Surg Am.* 1955;37:215-28.

- 11. Neer CS II. Replacement arthroplasty for glenohumeral osteoarthritis. J Bone Joint Surg Am. 1974;56:1-13.
- Neer CS II, Watson KC, Stanton FJ. Recent experience in total shoulder replacement. J Bone Joint Surg Am. 1982;64:319-37.
- Rockwood CA Jr, Matsen FA 3rd, editors. The shoulder. 2nd ed. Philadelphia: WB Saunders; 1998.
- 14. Roper BA, Paterson JM, Day WH. The Roper-Day total shoulder replacement. *J Bone Joint Surg Br.* 1990;72:694-7.
- Sanchez-Sotelo J, Wright TW, O'Driscoll SW, Cofield RH, Rowland CM. Radiographic assessment of uncemented humeral components in total shoulder arthroplasty. J Arthroplasty. 2001;16:180-7.
- Sperling JW, Cofield RH, O'Driscoll SW, Torchia ME, Rowland CM. Radiographic assessment of ingrowth total shoulder arthroplasty. J Shoulder Elbow Surg. 2000;9:507-13.
- Torchia ME, Cofield RH, Settergren CR. Total shoulder arthroplasty with the Neer prosthesis: long-term results. J Shoulder Elbow Surg. 1997;6:495-505.
- Gruen TA, McNeice GM, Amstutz HC. "Modes of failure" of cemented stemtype femoral components: a radiographic analysis of loosening. *Clin Orthop.* 1979;141:17-27.
- 19. Robertson DD, Yuan J, Bigliani LU, Flatow EL, Yamaguchi K. Threedimensional analysis of the proximal part of the humerus: relevance to arthroplasty. *J Bone Joint Surg Am.* 2000;82:1594-602.